

**Editor Board**

- ❖ Rovena Bode,  
Medical University of Tirana, Algeria
- ❖ Prof (DR) Kumari Sandhya  
Rajendra Institute Of Medical Sciences (RIMS), India
- ❖ Ahmad Al Nashar  
Al Andalus University, Syria
- ❖ Dr. Kapil Amgain  
Karnali Academy of Health Sciences (KAHS), Nepal
- ❖ Prof. (Dr.) .Shamim Akhtar  
NKP SIMS RC & LMH Nagpur, India
- ❖ Nameer Faiz  
Newham University Hospital, London
- ❖ Mehboob Alam Pasha  
Quest International University Perak, Malesiya
- ❖ Oleksandr Romanchuk  
International Humanitarian University, Uganda
- ❖ Abu-Hussein Muhamad  
Arab -American University, Germany
- ❖ Rabbanie Tariq  
University of Kashmir, India
- ❖ Mehdi Ebrahimi  
Prince Philip Dental Hospital, Hong Kong
- ❖ Dr. Syeed Mehbub Ul Kadir  
Bangladesh Eye Hospital and Institute, Bangladesh
- ❖ Dr. Kantilal daga  
Dr Vmmedical College Solapur, India
- ❖ Dr olorunfemi oluwadare  
University of Port Harcourt, Nigeria

**Contact Us**

Website : [www.iosrjournals.org](http://www.iosrjournals.org)  
Email : [support@iosrmail.org](mailto:support@iosrmail.org)



**Indexing:**

**Peer Reviewed Refereed Journal**



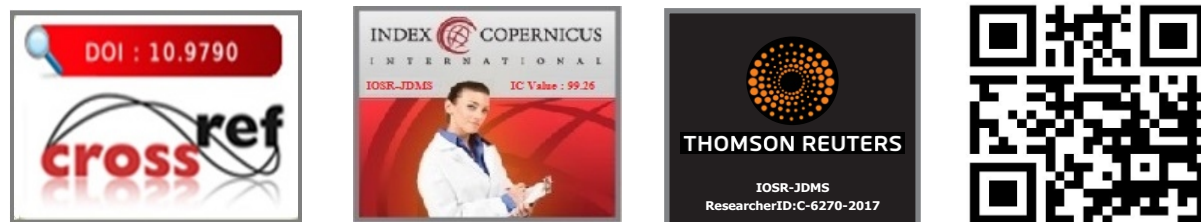

**Qatar Office:**

IOSR Journals  
Salwa Road  
Near to KFC and Aziz  
Petrol Station,  
DOHA, Qatar

**India Office:**

EHTP, National  
Highway 8, Block A,  
Sector 34, Gurugram,  
Haryana 122001

**Australia Office:**

43, Ring Road,  
Richmond Vic 3121  
Australia

**New York Office:**

8th floor, Straight hub,  
NS Road, New York,  
NY 10003-9595



**IOSR Journals**

International Organization  
of Scientific Research

e-ISSN : 2279-0853

Volume : 22 Issue : 2 Series-15

p-ISSN : 2279-0861

**IOSR-JDMS**

**Contents:**

Catastrophe averted: caesarean scar pregnancy masquerading as intrauterine pregnancy	01-03
Supernumerary Teeth in Premolar Region – Report of Two Cases	04-10
Guided Stents in Dental Implantology – A Review	11-17
MRI evaluation In Cases of Spinal tuberculosis	18-23
Role of MRI in diagnosing Ovarian and Adnexal pathologies	24-34
Role of Contrast Enhanced Computed Tomography in Evaluation of Renal lesions	35-45
Acute Fatty Liver of Pregnancy- Case Study at Tertiary Care Hospital	43-49
Role of Multidetector Ct in Diagnosis of Incidental Adrenal Lesions (Adrenal Incidentaloma)	50-58
Role of Three Dimensional Transvaginal Ultrasound in the Assessment of Uterine Lesions	59-65

*All Papers are indexed in Indian Citation Index Journal*